Study of Sexual Dimorphism by Bone Length, Width and Height Estimation in Left Talus

MAHMUD S¹, ALAM MR², CHOWDHURY M³, MOMENA Z⁴

Abstract

Introduction: Morphometric measurement of maximum anteroposterior length, maximum transverse width, talar height of talus are helpful for reconstruction and rehabilitation procedures, for identifying joint pathologies and help surgeons to plan preoperatively to design accurate talus bone prosthesis and talar implant. The morphometric data of talus can be used to prepare a database that can be used as landmarks for clinical exploration and research. Talus is an important bone for sex determination.

Methods: A cross sectional analytical study was carried out in the Department of Anatomy, Dhaka Medical College, Dhaka from January, 2018 to December, 2018. Maximum anteroposterior length, maximum transverse width, talar height were measured on 150 fully ossified dry human left talus by digital slide calipers.

Results: Mean (\pm SD) of maximum anteroposterior length (MAPL), maximum transverse width (MTW) and talar height (TH) was significantly higher (p<0.001) in male than in female.

Conclusion: Significant morphometric difference exists between male and female tali. The maximum anteroposterior length, maximum transverse width and height of talus were significantly higher in male than in female.

Key words: Length of talus, Width of talus, Height of talus

Journal of Green Life Med. Col. 2021; 6(1): 12-14

Introduction:

The talus is one of the seven tarsal bones in human body and it is the link between the foot and the leg through the ankle joint.¹The talus has a body, a neck and a head. The superior surface or trochlea of talus is gripped by two malleoli and receives the weight of the body from tibia. It transmits weight in turn dividing the weight between calcaneus on which the talar body rests and the forefoot via an osseoligamentous 'hammock' (spring ligament) that receives the rounded and anteromedially directed talar head.²

 Dr. Shaila Mahmud, Assistant Professor (Current Charge), Department of Anatomy, Green Life Medical College, Dhaka.

2. Dr. Md. Rafiqul Alam, Professor and Head, Department of Anatomy, United Medical College, Dhaka.

- Dr. Mahfuza Chowdhury, Assistant Professor, Department of Anatomy, Shaheed Tajuddin Ahmad Medical College, Gazipur.
- Dr. Zeenatul Momena, Assistant Professor (Current Charge), Department of Anatomy, Green Life Medical College, Dhaka.

Address of Correspondence: Dr. Shaila Mahmud, Assistant Professor (Current Charge), Department of Anatomy, Green Life Medical College, Dhaka, E-mail:mahmudshaila879@gmail.com Received: 10.05.2020 Accepted: 26.12.2020 Tibio-fibular mortice receives superior, medial and lateral articular surfaces of the body of talus. These articular surfaces have applications in designing ankle braces to ankle implants and in total ankle replacements.³

Accurate estimation and derivations of metric features can be obtained straight forwardly from talus, since this bone is compact and more durable. Even for designing and fabrication of prosthesis data of normal dimensions of talus is needed. Therefore the present study is taken up to have a baseline data regarding the dimensions of talus.As the talus is resisting degeneration for a long time unlike other bones the present study was undertaken to study talus for various morphological features.⁴

Talus is an important bone for sex determination. Peckmann et al⁵described that nine parameters of talus were sexually dimorphic. They were talar length, breadth and height, trochlear length and breadth, head-neck length, head height, posterior articular surface length and breadth. The accuracies for sex determination using parameters of talus were 80% to 81.7% in White South Africans stated by Bidmos and Dayal⁶, 80% to85.8% in Black South Africans by Bidmos and Dayal⁷ and 67.1%- 82.9% for Korean in Lee et al.⁸

Methods:

One hundred and fifty (150) fully ossified dry human left talus of unknown sexes were collected from Dhaka Medical College, Dhaka and Northern Medical College, Dhaka. Broken or incomplete bone, congenitally deformed bone were excluded from the study. Digital slide caliper and digital camera were used for the measurements. Sexes of the collected tali were determined by stepwise discriminant function analysis technique and grouped into male and female. Maximum anteroposterior length (MAPL) was measured by the linear distance between the most anterior point on the head and the most posterior point on the body of the talus.⁸ Maximum transverse width (MTW) was measured by the linear distance between the most medial and the most lateral points on the body.8 Talar height (TH) was measured as the distance between horizontal plane with the bone base and the highest point on the superior surface of the trochlea.⁹ Maximum anteroposterior length of talus [MAPL], Maximum transverse width of talus [MTW] and Talar height [TH] were measured three times, then the average value of each variable was taken and recorded in millimeter.

The study was approved by the Ethical Review Committee of Dhaka Medical College, Dhaka.

Results:

The present study was conducted on 150 fully ossified human left talus. Out of 150 left tali, 83 were male and 67 were female. After collection of data, statistical analysis was done by the software SPSS (Statistical Package for Social Sciences) for Windows, Version 22.0.

The mean \pm SD of maximum anteroposterior length was 54.9 \pm 2.2 mm with the range of 51.2 to 62.6 mm in male and 49.0 \pm 2.5 mm with the range of 43.5 to 53.8 mm in female. Mean maximum anteroposterior length was significantly higher (p<0.001) in male than female (Table I). The mean \pm SD of maximum transverse width was 39.8 \pm 1.2 mm with the range of 36.8 to 44.2 mm in male and 35.5 \pm 1.9 mm with the range of 30.9 to 38.5 mm in female. Mean maximum transverse width was significantly higher (p<0.001) in male than female and 35.5 \pm 1.9 mm with the range of 30.9 to 38.5 mm in female. Mean maximum transverse width was significantly higher (p<0.001) in male than female (Table I). The mean \pm SD of maximum talar height was 30.9 \pm 1.5 mm with the range of 28.1 to 36.9 mm in male and 27.4 \pm 2.3 mm with the range of 22.4 to 32.4 mm in female. Mean maximum talar height was significantly higher (p<0.001) in male than female (Table I).

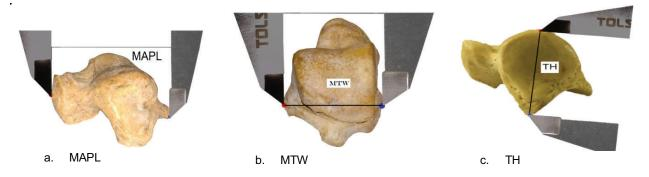

Fig.-1: *a)* measurement of maximum anteroposterior length of talus b) measurement of maximum transverse width of talus c) measurement of talar height

Variables	Male (n=83) Mean±SD	Female (n=67) Mean±SD	p value
length of talus (mm)	(51.2 - 62.6)	(43.5-53.8)	
Maximum transverse	39.8 ± 1.2	35.5 ± 1.9	< 0.001***
width of talus (mm)	(36.8-44.2)	(30.9-38.5)	
Talar height mm)	30.9 ± 1.5	27.4 ± 2.3	< 0.001****
	(28.1 - 36.9)	(22.4-32.4)	

 Table I

 Maximum anteroposterior length, maximum transverse width and talar height in male and female

Figures in parentheses indicate range. SD = Standard Deviation.

Comparison of values between male and female was done by Unpaired Student's 't' test

***= significant at p<0.001 n= sample size

Discussion:

Findings of the present study were significantly higher (p<0.001) in male than in female. This might be due to stronger and bigger male bones than that of female bones. Men are usually involved in most physical activities and exercises that improve and maintain the growth of bone. Other factors that affect bone growth are: genetic and environmental factors such as dietary pattern and occupation together with hormonal factors like growth hormones, testosterone for male and estrogens for female.¹⁰

In the present study the mean (\pm SD) of maximum anteroposterior length, maximum transverse width and talar height of left talus were similar (p<0.001) with the findings of Peckmann, et al⁵ who carried out a study on Spanish population, Bidmos and Dayal on South African White⁶ & Black population⁷, Lee, et al⁸ on Korean people, Abdelaleem, et al¹¹on Egyptian population, Gualdi-Russo¹² on Italian people, Javia, et al¹³ on Indian population. They all found higher values in male than in female (p<0.001).

Conclusion:

The present study was an attempt to construct data on different dimensions of fully ossified dry human left talus. Significant morphometric differences exist between male and female tali. The maximum anteroposterior length, maximum transverse width and talar height were found significantly higher in male than female (p<0.001). This may contribute to the understanding of the relative status of male and female talus in the context of morphometric variations around the world.

References:

- Ughade HM, Bhele AV, Shaikh S, Joge US. Morphometric study of human talus-a cross sectional study. Int J Anat Res. 2017;5(3.2):4265-8.
- Moore KL, Dalley AF and Agur AMR. ed. Clinically Oriented Anatomy. 7th Edition.Philadelphia:Lippincott Williams & Wilkins. 2014; 522-656.

- Jatin, G.B., Shailesh, P. M., Ajay, P.M. and Agarwal, G.C., 2015. Morphometry of the articular facets on the superior, medial and lateral surfaces of the body of talus and its clinical relevance. International Journal of Medical Research &Health Sciences. 4(3), pp. 531-534.
- 4. Sadanandam SS, Gangam RR. Determination of sex from the talus of Indian population using morphometrical analysis.International Journal of Pharma and Bio Sciences. 2016; 7(4): 732-739.
- Peckmann TR, Orr K, Meek S, Manolis SK. Sex determination from the talus in a contemporary Greek population using discriminant function analysis. Journal of Forensic and Legal Medicine. 2015 Jul 1;33:14-9.
- Bidmos MA, Dayal MR. Sex determination from the talus of South African whites by discriminant function analysis. Am J Forensic Med Pathol 2003;24(4): 322-8.
- Bidmos MA, Dayal MR. Further evidence to show population specificity of discriminant function equations for sex determination using the talus of South African blacks. J Forensic Sci 2004;49(6):1165-70.
- Lee UY, Han SH, Park DK, Kim YS, Kim DI, Chung IH, et al. Sex determination from the talus of Koreans by discriminant function analysis. J Forensic Sci 2012;57(1):166-71.
- Ari, I., and Kafa, I.M., 2009. Bone Length Estimation and Population-Specific Features of Calcaneus and Talus Bones of the Late Byzantine Era, *Coll.* Antropol, 33(2), pp. 613– 618.
- Otong, E. and Amaza, D., 2017, Sex Estimation from Talus in Adult North Eastern Nigeria. Lap Lambert Academic Publishing, [Online] Availableat:https://www.researchgate. net/publication/320504647_Sex_.
- Abd-elaleem SA, Abd-elhameed M, Ewis AA. Talus measurements as a diagnostic tool for sexual dimorphism in Egyptian population.Journal of Forensic and Legal Medicine. 2012 Feb 1;19(2):70-6.
- Gualdi-Russo E. Sex determination from the talus and calcaneus measurements. Forensic science international. 2007 Sep 13;171(2-3):151-6.
- Javia, M.D., Patel, M.M., Kubavat, D.M., Dixit, D. and Singel, T.C., 2013. Morphometry of the Talus on the Basis of Sexual Dimorphism. Indian Journal of Research, 3(5), pp. 208-212.